CASE REPORT

WILEY

Dacryops with extensive lacrimal and maxillary bone defects in four dogs

Andrea Steinmetz¹ | Wolf von Bomhard² | Christoph Mülling³

¹Small Animal Department, Leipzig University, Leipzig, Germany

²Specialized Practice for Pathology, Munich, Germany

³Institute of Veterinary Anatomy, Leipzig University, Leipzig, Germany

Correspondence

Dr. Andrea Steinmetz, Small Animal Department, Leipzig University, An den Tierkliniken 23, Leipzig 04103, Germany. Email: steinmetz@kleintierklinik.unileipzig.de

Abstract

Objective: To describe and discuss ventromedial orbital lacrimal gland or duct cysts (dacryops) in dogs with extensive bone defects based on their symptoms, results of diagnostic imaging and histopathological examination, and therapy and discuss their potential origin based on the morphology.

Animals studied: Four dogs of different breeds, age, and sex were presented with a unilateral round, slow growing, indolent, and non-tender process ventromedial to the nasal canthus of the eye.

Procedures: Transverse computed tomography showed a low-density, non-contrastenhancing cystic process ventromedial to the globe with extensive defects in the lacrimal and maxillary bones in all cases. The cystic character of the structure was confirmed by the aspiration of the brownish fluid without cellular and microbiological contents. For treatment, the cystic fluid was aspirated, and the sclerosing agent polidocanol was injected in three cases. Cystorhinostomy (nasal marsupialisation) was performed in one case as the first choice and in another case following failure of sclerotherapy. Histopathological examination of the cyst walls was performed in two cases and confirmed the diagnosis of dacryops.

Results: Follow-up between 2 and 18 months showed no recurrence and very good to excellent cosmetic results.

Conclusions: Aberrant lacrimal gland or duct tissue with secondary development of dacryops should be included in the differential diagnoses of ventromedial orbital cysts. Large cysts near the lacrimal drainage system with extensive bone defects in dogs should be treated by nasal marsupialization. Treatments such as evacuation of the cyst and inducing sclerosis (sclerotherapy) should be reserved for exceptional cases.

KEYWORDS

cystorhinostomy, dacryops, diagnostic imaging, dog, sclerotherapy, ventromedial orbital cysts

1 | INTRODUCTION

Fluid-filled lesions of the periorbital region are rare in humans and companion animals. Nevertheless, there are several glandular and saccular structures in the periorbital region, which have the potential to produce a cystic lesion. The respective location of the cyst has been described as the most important clinical indicator of the tissue of origin.¹ As an

This is an open access article under the terms of the Creative Commons Attribution-NonCommercial-NoDerivs License, which permits use and distribution in any medium, provided the original work is properly cited, the use is non-commercial and no modifications or adaptations are made. © 2021 The Authors. *Veterinary Ophthalmology* published by Wiley Periodicals LLC on behalf of American College of Veterinary Ophthalmologists.

example, a odontogenic parakeratinized cyst was reported to result in exophthalmos and palatine, maxillary, and zygomatic bone erosion in a dog.² Ventromedial lacrimal orbital cysts have been named inconsistently in veterinary literature: for example dacryops^{1,3–5} maxillary bone epithelial cyst,^{6,7} periorbital cyst with bone defect,⁸ orbito-nasal cyst,⁹ dysontogenetic cyst,¹⁰ naso-lacrimal duct cyst,¹¹ and periorbital epidermoid cyst.¹²

Orbital cysts close to the naso-lacrimal system but without any physical anatomical connection were described in some of these case reports, in dogs^{1,3,5,6,12} and a horse.⁴

The aims of the present study were to describe a special type of ventromedial orbital cyst independent of the naso-lacrimal duct (NLD) with extensive bone defects in dogs. We hereby present the symptoms, results of diagnostic imaging and histopathology, and therapy, as well we discuss the potential origin of the lesion based on morphology.

2 | MATERIALS AND METHODS

A 4-year-old male German pinscher (case 1), an 11-yearold male miniature dachshund (case 2), a 3-year-old male Bernese mountain dog (case 3), and a 10-year-old female mixed-breed dog (case 4) were presented with a unilateral round, slow-growing process medio-ventral to the nasal canthus of the eye. (Figure 1).

Clinical data were obtained by slit-lamp-biomicroscopy (SL 17, Kowa company Ltd.) (cases 1–4), control of the patency of the NLD by Jones test (cases 1–3), aspiration and cytologic and microbiologic analyses of the cyst contents (cases 1, 2 and 4). Further investigations performed were computed tomography (CT) (cases 1–4), testing the passing ability for drainage during the surgery and histopathological examination of the cystic wall (cases 3 and 4). The clinical data of the animals are summarized in Table 1.

All dogs were anaesthetized for CT and subsequent therapy. Anesthesia was induced intravenously with 0.5 mg/kg diazepam (Faustan®, Temmler Pharma) and 0.5 mg/kg levomethadone in a fixed combination with 0.025 mg/kg fenipramide (L-Polamivet®, Intervet). Anesthesia was maintained via endotracheal intubation with 1% isoflurane (Isofluran CP, CP Pharma) dissolved in oxygen at a flow rate of 10 mL/kg/min. In cases 1, 2, and 4, the cysts were tapped with a venous catheter (22 G, Vasofix®, Braun). The maximum possible amount of cystic fluid was aspirated after removing of the stylet. Thereafter, 1–2 mL (depending on cyst size) of the sclerosing agent polidocanol (Aethoxysklerol® 1%, Chemische Fabrik Kreussler & Co. GmbH) was injected.

Cystorhinostomy was performed in case 3 as the first choice and in case 4 following failure of sclerotherapy: First, a small silicone tube was passed down the lacrimal duct from the upper punctum lacrimale to protect and delineate the ductal system during the surgical procedure. Subsequently, a skin incision was made beginning 1 cm distal to the medial canthus about 4 cm in the caudoventral direction. Using the lateral approach, the fibrous tissue was bluntly and sharply dissected, the outer wall of the cyst was opened and the fluid was removed. Marsupialisation of the cyst to the nasal cavity was performed by complete resection of the inner cystic wall. Subsequently, the lateral fibrous and subcutaneous tissues were meticulously closed with Sultan's diagonal sutures using 3/0 polydioxanon (PDS®, Ethicon) to create adequate and firm coverage of the bone defect. The skin was closed with interrupted sutures using 4/0 polyamide (Ethilon®, Ethicon) (Figure 2).

Systemic robenacoxib 1 mg/kg (Onsior®, Elanco) was administered orally s.i.d for 3 days for analgesia postoperatively in cases 3 and 4 and in case 1 after rupture of the cystic wall. Amoxicillin-clavulanic acid 20 mg/kg (Synulox®, Zoetis) was administered orally b.i.d. for 10 days postoperatively in cases 3 and 4.

Follow-up was done clinically (in case 4) and by phone (in cases 1–3) and included assessment of recurrence of the cystic structure, cosmetic results, and the presence of lacrimal discharge.

3 | RESULTS

An overview of the clinical data, therapies, and outcomes is presented in Table 1.

The patients of the study were middle aged to old, dogs from different breeds and gender. Time between onset of the appearance of the cystic process and presentation of the animals to our hospital was more than 6 months in all cases.



FIGURE 1 Case 1–4: cystic process medio-ventral to the nasal canthus of the eye

TABLE 1 Clinical data, therapies, and outcomes of the four cases

-WILEY	3

Case	1	2	3	4
Case	1			
Breed	German Pinscher	Miniature Dachshund	Bernese Mountain Dog	Mixed breed
Age (years)	4	11	3	10
Gender	Male	Male	Male	Female
Affected Orbita	Left	Left	Left	Right
Time between onset and presentation (months about)	7	6	8	>12
Estimated diameter of the cystic process (cm)	1.5	2.5	2.5	3
Slit-lamp findings	Serous discharge	Serous discharge nucleosclerosis	Serous discharge	Serous discharge nucleosclerosis
Patency of the Naso-lacrimal duct (therapy ahead)	Jones 2 negative	Jones 1 and 2 negative	Jones 1 negative; during the operation confirmed by passability for drain	During the operation confirmed by passability for drain
Cystic fluid	Serous brown fluid	Serous brown fluid	Serous brown fluid	Serous brown fluid
Cystic fluid analyses	Some protein; small amount of hemosiderophages, lytic cells, some neutrophils	Some protein, some neutrophils	n.e.	Some protein, small amount of hemosiderophages, epithel cells, neutrophils, lymphocytes
Microbiologic analyses of the cystic fluid	Negative culture	Negative culture	n.e.	Negative culture
Diagnostic imaging	Computed tomography (CT)	СТ	СТ	СТ
Therapy	Two times: Aspiration of the cyst fluid and instillation of 1 ml polidocanol	Aspiration of the cyst fluid and instillation of 1 ml polidocanol	Cystorhinostomy	First: Aspiration of the cyst fluid and instillation of 2 ml polidocanol Second: Cystorhinostomy
Aftercare	Only after the first injection: robenacoxib 1 mg/kg sid for 3 days	None	Amoxicillin- clavulanic acid 20 mg/kg bid for 10 days robenacoxib 1 mg/kg sid for 3 days	Amoxicillin-clavulanic acid 20 mg/kg bid for 10 days robenacoxib 1 mg/kg sid for 3 days
Histopathology cyst wall	n.e.	n.e.	Attenuated epithelium, rarely a double layer of cuboidal cells could be appreciated	Attenuated epithelium, rarely a double layer of cuboidal cells could be appreciated; occasionally epithelial lining with replacement by granulation tissue
Follow-up (months)	18	2	5	2
Recurrence after last therapy	No	No	No	No

TABLE 1 (Continued)

^₄ WILEY

Case	1	2	3	4
Lacrimal discharge at last control	None	Very little mucoid fluid	Very little mucoid fluid	Very little mucoid fluid
Cosmetic result at last control	Excellent	Very good Small indentation	Very good Small indentation	Excellent

Abbreviation: n.e., not examined.

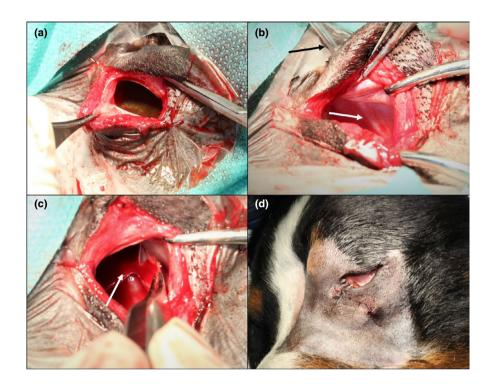

FIGURE 2 Case 3: Cystorhinostomy; (A) view in the cyst which is filled with opaque brownish fluid; (B) the drain (black arrow) in the NLD can be seen outside the cyst (white arrow); (C) resection of the medial cyst wall (arrow); (D) the lateral fibrous and subcutaneous tissues were used to create a firm coverage of the bone defect

The left side was affected in all male dogs; whereas, the female neutered dog presented with the condition on the right side. All dogs in this study showed a unilateral round, indolent, and non-tender cystic process (diameters 1.5-3 cm) medio-ventral to the nasal canthus of one eye in the region of the lacrimal sac and serous discharge in the same eye. Slit-lamp examination did not reveal any other abnormalities. The NLD was obstructed on the affected side before treatment but not on the contralateral side, as determined by the Jones test (cases 1–3).

A large expansive lesion destroying the maxilla and the ethmoid turbinates (partially) could be seen on transverse CT in all four cases. The lesion was filled with dense fluid material that did not demonstrate contrast enhancement (Figure 3). The proximal bony portion of the NLD did not reveal any abnormalities. The NLD could be clearly distinguished from the cystic structure in all cases based on the presence of a thin membrane between the two (Figure 4). Dacryocystorhinography was attempted, however was unsuccessful due to immediate back flow of the contrast medium when injected in the dorsal lacrimal tubule. Cystic content in all cases was an opaque brownish fluid with some protein, and non-diagnostic cytologic and negative culture findings (cases 1, 2, and 4; see Table 1).

In case 1, the thin medial cystic wall ruptured during the first injection of polidocanol. After this event, the nose was kept low and the fluid was aspirated immediately. No further complications were observed, and the polidocanol injection was repeated three months after the recurrence at three weeks. No recurrence was observed after the second sclerotherapy. In case 2, the first injection of polidocanol was successful with no recurrence within the follow-up period. In case 4, recurrence was noticed three weeks after the injection, and the two dogs (case 3 and 4) underwent cystorhinostomy.

Histopathological examination revealed that the cystic structure was surrounded by an attenuated epithelium consisting of a double layer of cuboidal cells characteristic of excretory ducts of glands. Occasionally, disruption of the epithelial lining (ulceration) was observed with replacement by granulation tissue. The epithelium had FIGURE 3 Cases 1-4: transverse CT image: a large expansile lesion destroying the maxilla and partially ethmoid turbinates can be seen Case 1 Case 2 Case 3 Case 4

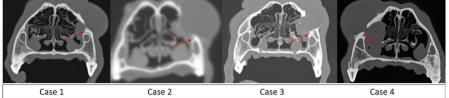

FIGURE 4 Cases 1–4: transverse CT image: the proximal bone part of the naso-lacrimal duct was without abnormalities. The NLD can be clearly distinguished from the cystic structure in all cases by a thin membrane between the two (arrows)

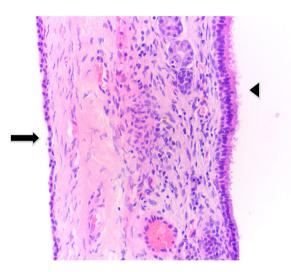

FIGURE 5 Case 3: Histopathological findings of the medial cyst wall: HE staining, 20x, a double layer of cuboidal cells can be seen (arrow), the bone was atrophic, contralateral epithel of the nasal mucosa (arrowhead)

subjacent fibrovascular tissue with embedded apocrine glands, dilated blood vessels, and few macrophages and lymphocytes. The underlying bone was completely atrophied. Normal mucosa was present on the opposite side (Figure 5).

There was no recurrence and very good to excellent cosmetic results were achieved in all animals during the follow-up period (Figure 6). There was no discernible conjunctival irritation or serous discharge. Therefore, the patency of the NLD could be reasonable ascertained.

4 | DISCUSSION

4.1 | Differential diagnosis and etiopathogenesis

The cystic process on the medio-ventral orbital region in the dogs included in this study appeared clinically similar to that of a dacryocystocele (DC) in humans.^{13,14} Dacryocystocele DC is a diffuse enlargement of the lacrimal sac due to narrowing or obstruction of the naso-lacrimal duct. In humans, it is frequently observed in newborns due to congenital lacrimal system stenosis or rarely as acquired DC.^{14–16}

However, in all four animals included in this study, the naso-lacrimal drainage system was intact and did not communicate with the cyst. This was confirmed by cannulation at the time of surgery in cases 3 and 4 [a naso-lacrimal catheter could be placed before surgery and was not visible in the cyst, but was close to the cystic wall (Figure 2B)], CT images, and disappearance of the serous epiphora in all cases after reduction of the cyst. The flow of the NLD was obstructed and compressed from the external aspect only before therapy in all cases. Based on these findings, DC could be ruled out as a differential diagnosis. This is in accordance with the current veterinary literature. Van der Woerdt et al¹⁷ identified a cystic dilatation of the naso-lacrimal system distal to the naso-lacrimal sac: focal inflammation of the NLD in three dogs that resulted in obstruction, development of a cystic dilatation in the superior portion of the NLD, and recurrent dacryocystitis. The occurrence of DCs in companion animals is not known because there are no studies on the condition.

The morphological features revealed by histopathological examination supported the diagnosis of a dacryops. A



FIGURE 6 Case 2: clinical presentation post polidocanol; Cases 3 and 4: postsurgical

partially cystic proliferation and a cystic structure surrounded by an attenuated epithelium consisting of a double layer of cuboidal epithelial cells,^{18,19} characteristic of the excretory duct associated with lobules of lacrimal gland tissue clearly suggest cyst formation from a glandular excretory duct and/ or glandular tissue.

Dacryops in companion animals have been reported in the conjunctiva and in the ventromedial site of the orbit in $dogs^{12,20}$ and at the third eyelid of cats²¹. In humans, and in the ventromedial site of the orbit in $dogs^{12,20,21}$ dacryops is an uncommon benign cystic lacrimal gland tissue neoplasm. The exact etiology of dacryops remains unknown.²² Cysts of ectopic glands have been reported to persist in some humans¹⁸ and could be considered among animals in the present study as well, as there is no normal lacrimal gland tissue in the ventromedial orbital region. Furthermore, no connection to the lacrimal gland of the third eyelid and the caruncle could be determined in the cases included in this study. The most common location of ectopic lacrimal gland tissue in humans is the epibulbar conjunctiva (62%), and other locations include the orbital (16%), eyelid (11%), intraocular (9%), lacrimal sac (2%), and nasal mucosa (0.6%) sites.²³ One case report on humans stated that the development of an orbital ectopic lacrimal gland cyst is extremely rare.²⁴ One case report on humans stated that the development of an orbital ectopic lacrimal gland cyst is extremely rare.²⁴ It was originally suggested that such cysts form secondary to ductal occlusion and subsequent build-up of secretions; however, this hypothesis has not been supported experimentally. One study discussed dysfunction of the rich neural plexus around the ductules in conjunction with periductular inflammation, which induced scarring. More recently, it has been hypothesized that some variants may form secondary to chronic inflammation of the lacrimal gland, causing a secondary immune response by the conjunctiva-associated lymphoid system with oversecretion of IgA and an osmotic effect resulting in cyst formation.^{25,26}

Green and Zimmermann²⁷ postulated a pathogenesis that small sequestrations could migrate more deeply into the orbital soft tissues when the lacrimal anlage was laid down by evagination of the supratemporal embryonic conjunctival epithelium into the anterior orbital soft tissues. In the case of an orbital cyst without physical association with the NLD in a dog, the authors assumed that the duct epithelium "immigrate" into the adjacent maxillary process and subsequently developed into an expanding cystic structure.⁶ The findings of the present study provide evidence of a similar mechanism.

4.2 | Diagnostic imaging and therapies

Orbital cysts in humans and companion animals can be identified by sonography,^{12,28} radiography,^{3,6} magnetic resonance imaging,²⁹ and CT imaging,^{4,8–10,14,29,30} and the latter has been preferred in more recent studies. CT features of cysts due to ectopic lacrimal gland tissues have been described as non-aggressive destruction of surrounding osseous structures depending on the location (turbinates, nasal/lacrimal/maxillary bone)^{8,31} as could be seen in all four animals in the present study (Figure 3). The NLD could be clearly distinguished from the cystic structure in all four dogs in this study based on the presence of a thin membrane between them (Figure 4). A normal naso-lacrimal system could be identified which was closely associated, but did not communicate with the cystic mass. This has also been observed in the study by Ota and Pearce⁵ who reported on dacryocystorhinography in three young Labradors as well as in few other case studies conducted on dogs^{1,3,5,6,12} and a horse.⁴

Unfortunately, dacryocystorhinography could not be performed in this study.

Therapies for ventromedial orbital cysts in companion animals reported in other studies include use of a sclerosing agent^{10,11,32} and complete excision.^{1,4,6,9,10,12} DCs in humans, which lie in the ventromedial orbit similar to dacryops in the four dogs included in this study, have been treated by external¹⁴ and endoscopic^{13,16,33} dacryocystorhinostomy.

The sclerosing agent polidocanol 1% has been used with variable outcomes in dogs.^{10,11,32} In this study, polidocanol was applied in cases 1,2, and 4. Success was achieved in case 2 despite the large size of the cyst; however, polidocanol application resulted in failure in cases 1 and 4. In case 1, the first instillation had to be terminated because the thin medial wall burst during procedure. Even if the second attempt in cases 1 was successful and there was no communication in all cases between the cysts and the NLD, polidocanol should be injected carefully considering the risk of complications and/or adverse effects.

Surgical intervention was planned in case 3 as the first choice and in case 4 after failure of the polidocanol injection.

Lateral dacryocystorhinostomy or marsupialisation was chosen to create a firm coverage of the huge bone defect that which would not have been possible by endoscopic intervention. External and endoscopic dacryocystorhinostomy have similar success rates in humans.³⁴

In the case of NLD obstruction alone, canaliculorhinostomy has been reported to be successful in dogs and cats.³⁵ The dogs in the present study showed good functional and cosmetic outcomes.

Limitations of this study include its retrospective nature of the study, small sample size, and the relatively short follow-up period in two cases. Only 1 of the animals included in this study could be examined at our hospital. The others were controlled by a referring veterinarian and/or by photographic documentation. Furthermore, the Jones 1 test or NLD flushing could not be performed after therapy in case 4 because of the challenges in controlling the dog. However, due to patency of the NLD in cases 3 and 4 during surgery and the absence of serous epiphora in all four cases the integrity of the NLD could be strongly supposed.

5 | CONCLUSIONS

In cases of ventromedial orbital cysts, aberrant lacrimal gland, and ductal tissue with secondary development of dacryops should be included in the differential diagnosis. Large cysts near the lacrimal drainage system with extensive bone defects in dogs should be treated by nasal marsupialisation. Evacuation of the cyst and sclerotherapy should be reserved for exceptional cases. Further research is indicated, including immunohistological characterization of the tissues, for clarification of the origin of the cyst in this anatomical region. In addition, prospective studies must be conducted on a larger sample size with surgical intervention.

ORCID

Andrea Steinmetz D https://orcid.org/0000-0001-7256-6837

REFERENCES

- Martin CL, Kaswan RL, Doran CC. Cystic lesions of the periorbital region. *Compend Contin Educ Pract Vet.* 1987;10(9): 1022-1025.
- Holly VL, Zwicker LA, Starrak G, et al. Odontogenic parakeratinized cyst resulting in exophthalmos and palatine, maxillary, and zygomatic bone erosion in a dog. *Vet Ophthalmol*. 2018;21(5):539-543.
- Grahn BH, Mason RA. Epiphora associated with dacryops in a dog. J Am Anim Hosp Assoc. 1995;31(1):15-19.
- Dawson C, Dixon J, Lam R, Priestnall SL, Escanilla N. Differential diagnoses, investigation, and management of a periocular swelling close to the nasolacrimal duct in a horse - A case report of Dacryops. *Vet Ophthalmol*. 2016;19(5):427-431.

- 5. Ota J, Pearce JW, Finn MJ, Johnson GC, Giuliano EA. Dacryops (lacrimal cyst) in three young labrador retrievers. *J Am Anim Hosp Assoc*. 2009;45(4):191-196.
- Featherstone H, Llabres DF. Maxillary bone epithelial cyst in a dog. J Small Anim Pract. 2003;44:541-545.
- Lin C-T, Tasi W-C, Hu C-K, Lin N-T, Huang P-Y, Yeh L-S. Maxillary bone epithelial cyst in an adult miniature schnauzer. *J Vet Med Sci.* 2008;70(9):1001-1004.
- Ito K, Asano K, Urano T, et al. Periorbital cyst with bone defect in a dog. J Vet Med Sci. 2006;68(7):747-748.
- Zemljič T, Matheis FL, Venzin C, et al. Orbito-nasal cyst in a young European short-haired cat. *Vet Ophthalmol.* 2011;14(Suppl 1): 122-129.
- Allgöwer I, Sahr S, Burger M. A presumed dysontogenetic orbital cyst in a dog: (abstract). Meeting of the European College of Veterinary Ophthalmologists. 2015.
- Zimmerman KL, Stefanacci JD, Greenberg SM. Use of 1% polidocanol and pre- and post-computed tomography for treatment of a suspected nasolacrimal duct cyst in a dog. *Vet Ophthalmol*. 2019;22(3):374-380.
- Davidson HJ, Blanchard GL. Periorbital epidermoid cyst in the medial canthus of three dogs. J Am Vet Med Assoc. 1991;198(2):271-272.
- Koltsidopoulos P, Papageorgiou E, Konidaris VE, Skoulakis C. Idiopathic acquired dacryocystocele treated with endonasal endoscopic dacryocystorhinostomy. *BMJ Case Rep.* 2013;2013:bcr2013200540.
- Anwar MJ, Choudhry SA, Aadil M, Asif A, Ameer A. Idiopathic acquired dacryocystocele presenting only with epiphora: a very rare case report. *Cureus*. 2017;9(9):e1653.
- Wasserman BN, Schnall BM, Levin AV. Sequential bilateral dacryocele. Arch Ophthalmol. 2011;129(1):104-105.
- Bhaya M, Meehan R, Har-El G. Dacryocystocele in an adult: endoscopic management. *Am J Otolaryngol.* 1997;18(2):131-134.
- van der Woerdt A, Wilkie DA, Gilger BC, Smeak DD, Kerpsack SJ. Surgical treatment of dacryocystitis caused by cystic dilatation of the nasolacrimal system in three dogs. *J Am Vet Med Assoc*. 1997;211(4):445-447.
- von Domarus H. A lacrimal gland cyst in the orbit. J Cranio-Maxillo-Fac Surg. 1987;15(2):106-109.
- Kacerovska D, Michal M, Ricarova R, Frdlikova D, Sosna B, Kazakov DV. Apocrine secretion in lacrimal gland cysts (dacryops): a common but underrecognized phenomenon. *J Cutan Pathol.* 2011;38(9):720-723.
- Lamagna B, Peruccio C, Guardascione A, et al. Conjunctival dacryops in two golden retrievers. *Vet Ophthalmol.* 2012;15(3):194-199.
- Sritrakoon N, Maneesaay P, Karntip W, Thayananuphat A. Dacryops of the third eyelid in a cat. *Vet Ophthalmol*. 2016;19(Suppl 1):143-145.
- Tanaboonyawat S, Idowu OO, Copperman TS, Vagefi MR, Kersten RC. Dacryops - A review. Orbit. 2020;39(2):128-134.
- Nagendran S, Alsamnan M, Strianese D, Malhotra R. Ectopic lacrimal gland tissue: a systematic review. *Ophthalmic Plast Reconstr Surg.* 2020.
- Kao SC, Yeh LK, Tsai CC, Hsu WM. Ectopic lacrimal gland cyst of the orbit. *Chin Med J*. 2000;63(4):334-338.
- Lam K, Brownstein S, Jordan DR, Jastrzebski A. Dacryops: a series of 5 cases and a proposed pathogenesis. *JAMA Ophthalmol.* 2013;131(7):929-932.

- * WILEY
- Jakobiec FA, Zakka FR, Perry LP. The cytologic composition of dacryops: an immunohistochemical investigation of 15 lesions compared to the normal lacrimal gland. *Am J Ophthalmol.* 2013;155(2):380-396.e1.
- Green WR, Zimmerman LE. Ectopic lacrimal gland tissue. Report of eight cases with orbital involvement. *Arch Ophthalmol*. 1967;78(3):318-327.
- Delgado E. Dacryops of the lacrimal gland in a dog. Vet Ophthalmol. 2013;16(2):153-158.
- 29. Gokce E, Beyhan M, Acu B, Deniz DH. Computed tomography and magnetic resonance imaging findings of acquired dacryocystoceles. *Clin Imaging*. 2014;38(3):241-245.
- Başar E, Pazarli H, Ozdemir H, Kaner G. Subconjunctival cyst extending into the orbit. *Int Ophthalmol.* 1998;22(6):341-343.
- 31. Schwarz T, Saunders J, eds. *Veterinary Computed Tomography*. Ames, IA: Wiley Blackwell; 2011.
- Stuckey JA, Miller WW, Almond GT. Use if a sclerosing agent (1% polidocanol) to treat an orbital mucocele in a dog. *Vet Ophthalmol*. 2012;15(3):188-193.

- 33. Eloy P, Martinez A, Leruth E, Levecq L, Bertrand B. Endonasal endoscopic dacryocystorhinostomy for a primary dacryocystocele in an adult. *B-ENT*. 2009;5:179-182.
- Ben Simon GJ, Joseph J, Lee S, Schwarcz RM, McCann JD, Goldberg RA. External versus endoscopic dacryocystorhinostomy for acquired nasolacrimal duct obstruction in a tertiary referral center. *Ophthalmology*. 2005;112(8):1463-1468.
- Wallin-Haakansson N, Berggren K. Canaliculorhinostomy as a treatment for nasolacrimal duct obstruction in dogs and cats. J Small Anim Pract. 2020;61(6):346-353.

How to cite this article: Steinmetz A, Bomhard W, Mülling C. Dacryops with extensive lacrimal and maxillary bone defects in four dogs. *Vet Ophthalmol*. 2021;00:1–8. https://doi.org/10.1111/vop.12860